

Hemorrhoids

- Dr. Srikanta Choudhury

Name: Mrs. Chabi Das.

Age: 35 Years.

Sex : Female.

Religion: Hinduism.

Occupation: Service in Health Department.

Address: Kanaipur Colony, Kanaipur, Hooghly.

Date of Case Taking: June 10, 1999.

Mrs. Chabi Das, 35 years, a housewife of Kanaipur, Hooghly in West Bengal was suffering from bleeding piles since last 10 years. She was previously under treatment of a local homoeopath for at least 4 years, who failed to cure. Only bleeding was subsided. Since last 6 months, problem had seriously aggravated and forced her to go to an allopath for immediate relief, though her family faiths in homoeopathy. The G. P. tried to relieve for a month and then refer to a Surgeon. The Surgeon was engaged in Kolkata's Nil Ratan Sarkar Hospital and Medical College, run by the state government. After clinical and pathological observation, she was advised for admission on a specific date. On that day, Mrs. Das had gone to be admitted at the NRS but found the Surgeon was on leave for 15 days. Only then, her family opted to consult a second homoeopath considering the operation may be averted and the problem is over.

Her husband, a patient of severe eczema, was treated by my father late Dr. Harimohan Choudhury. They came to me on June 10, 1999 with a mind that Dr. Choudhury's method of treatment can cure her. Within a few months, she was fully cured. It was possible by following the latest scientific advice of our Master Hahnemann, i.e. in LM potency.

Main Problem:

Hemorrhoids since last 10 years. Previously there was bleeding but prolong homoeopathic treatment subsided that. Aching aggravates after stool and relieved by hot application. Severe burning in the rectum with dryness sensation. Feels as if a bunch of sticks in the rectum. Pain also in back.

Other Complains:



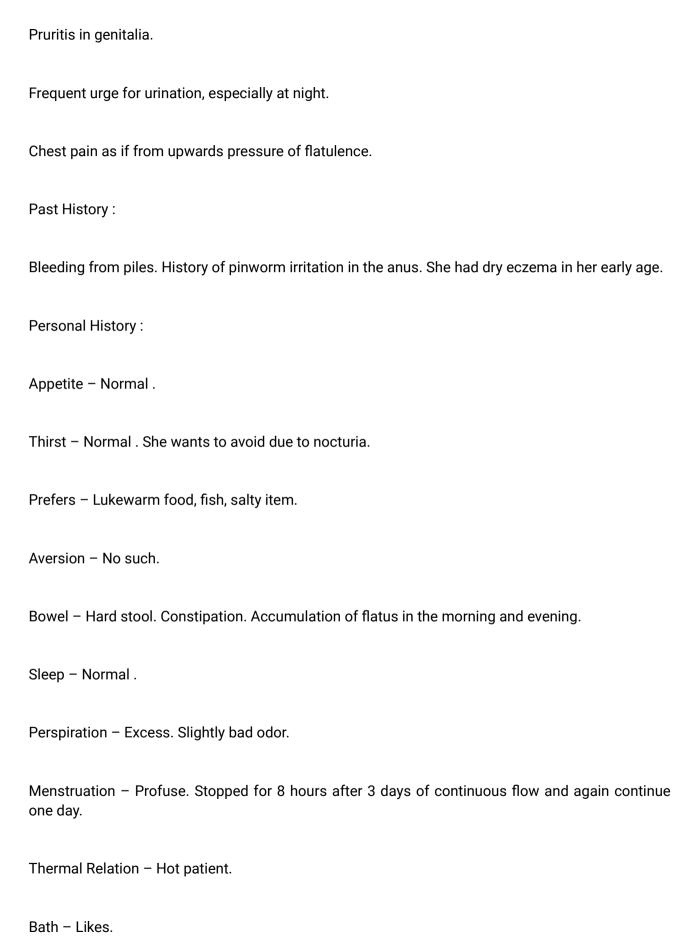



Habit -Tea.
Mental Symptoms :
Forgetful, active, hurried, obstinate. Slight cause makes her irritated.
Family History :
Mother – Diabetes mellitus, Piles.
Father – Rheumatic trouble.
On Physical Examination :
B. P. – 118 / 76,
Pulse - 76.
Soft warts on the neck.
Pathological Findings:
Serum Glucose (R) – 150.
Treatment :
Symptoms covered:
1. Hemorrhoid

2. Fells of small sticks in the rectum



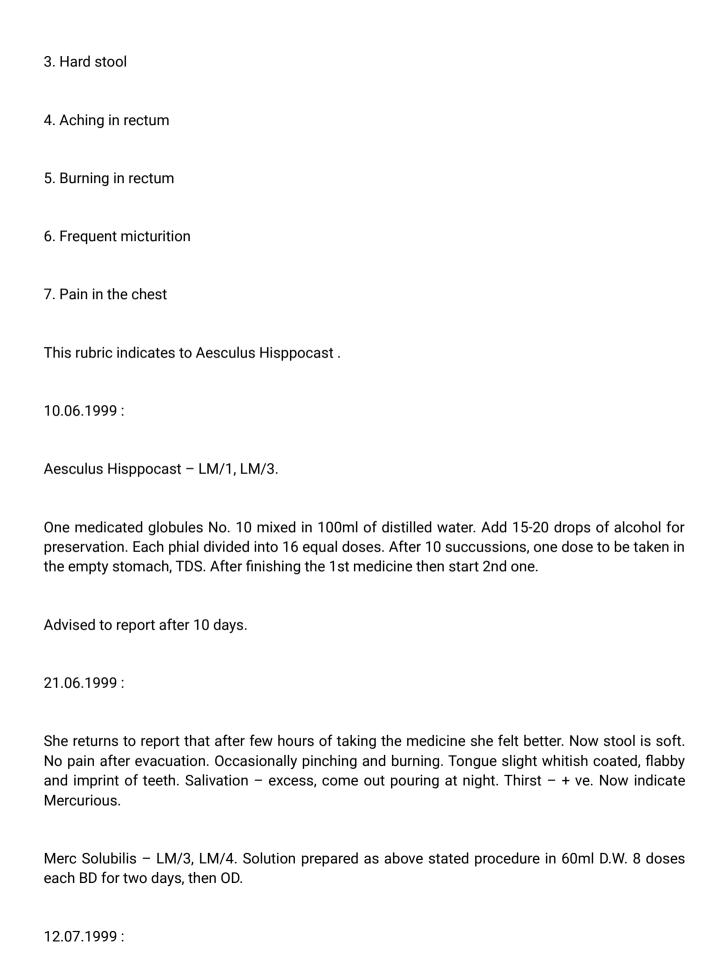



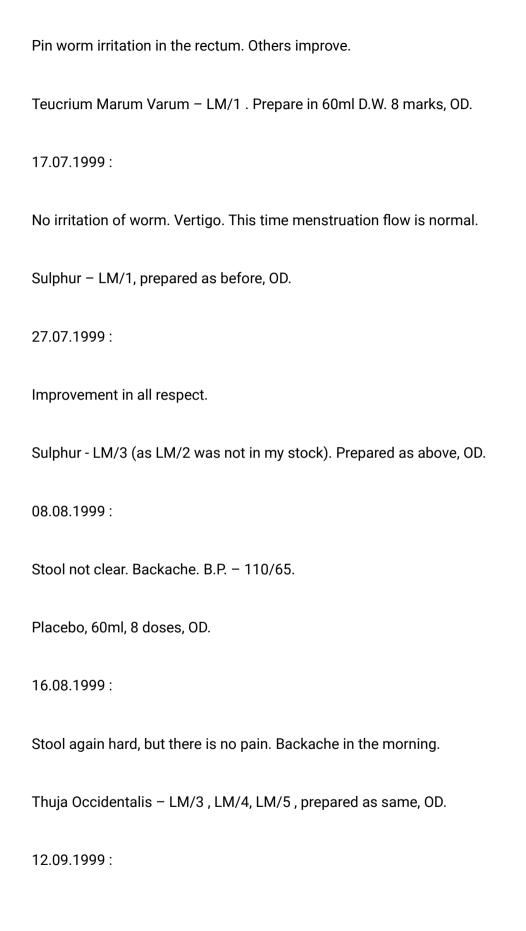



The rectal pain again aggravates since last 3 days. Needs additional strains for evacuation. Bleeding from rectum.

Ratanhia – LM/1, LM/2, prepared in 60ml D.W. 8 marks, OD.
29.09.1999 :
Improvement. Menstruation twice in this month.
Thuja Occidentalis - LM/7 to LM/11 . All was given in 60ml with 8 marks, OD
09.10.1999 :
Stool clear. Again irritation of worms.
Tuberculinum - LM/6 to LM/8 , prepared as same, OD.
18.10.1999 :
Severe bleeding started as it was at the initial stage. The patient was puzzled and thought that an operation would be the only solution as the trouble was intolerable. She seeks my opinion. She was asked to wait and watch for a few days.
Placebo – 2 phials prepared as before, One dose daily.
There was no report from her quarters for a long time. After almost a year-and a-half, her husband came to me for the treatment of their daughter. In course of conversation, he quipped, "She is all right now".
Surprised I asked, "Well, operation cured her then?"
"No sir, not at all. With your wonderful medicine she is well now".